

Vent. rate 107 BPM
PR interval 148 ms
QRS duration 80 ms
QT/QTc 336/448 ms
P-R-T axes 258 36 260

1

Sp #3

Referred by:

Unconfirmed



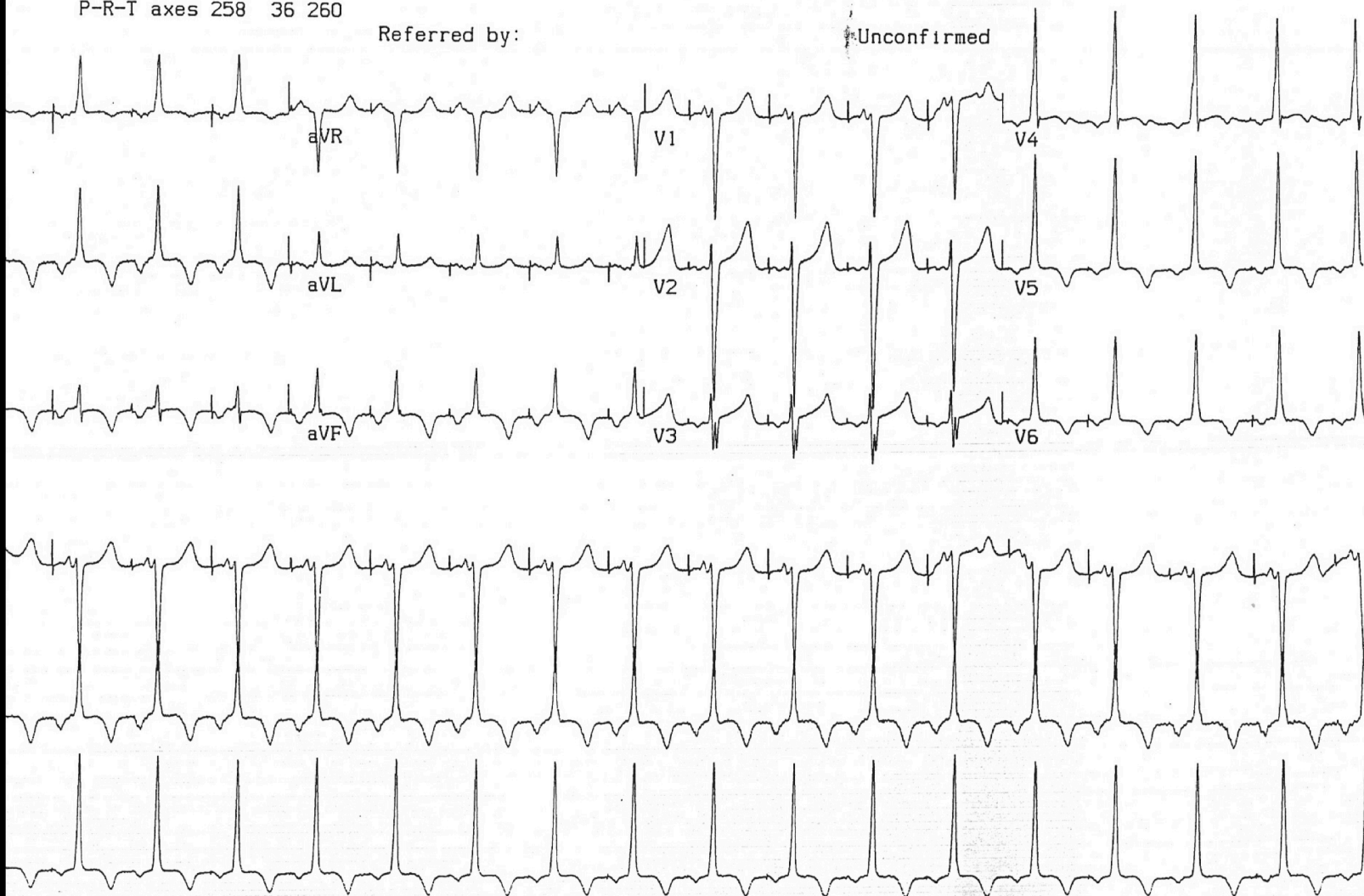

2



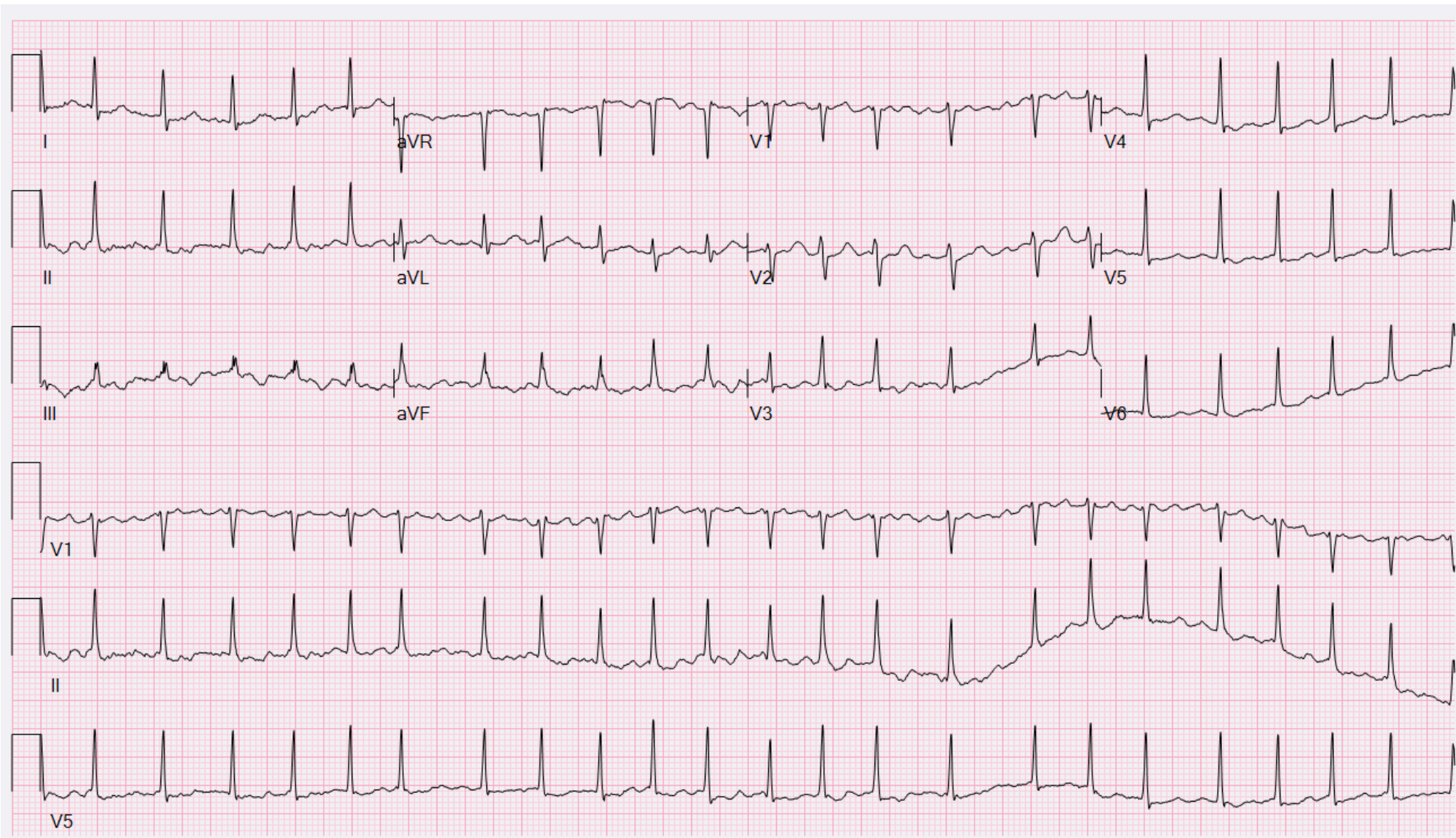

3



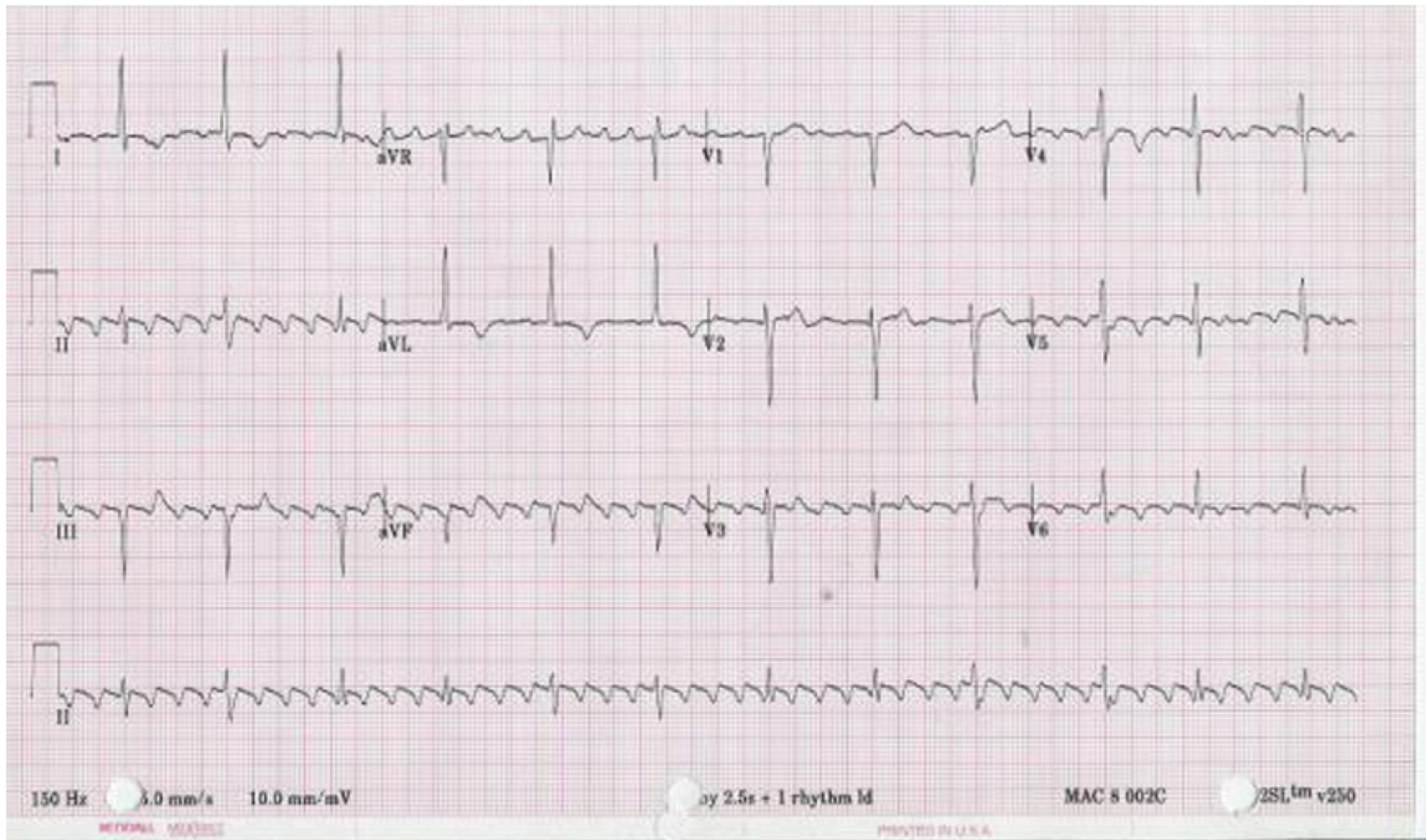

4

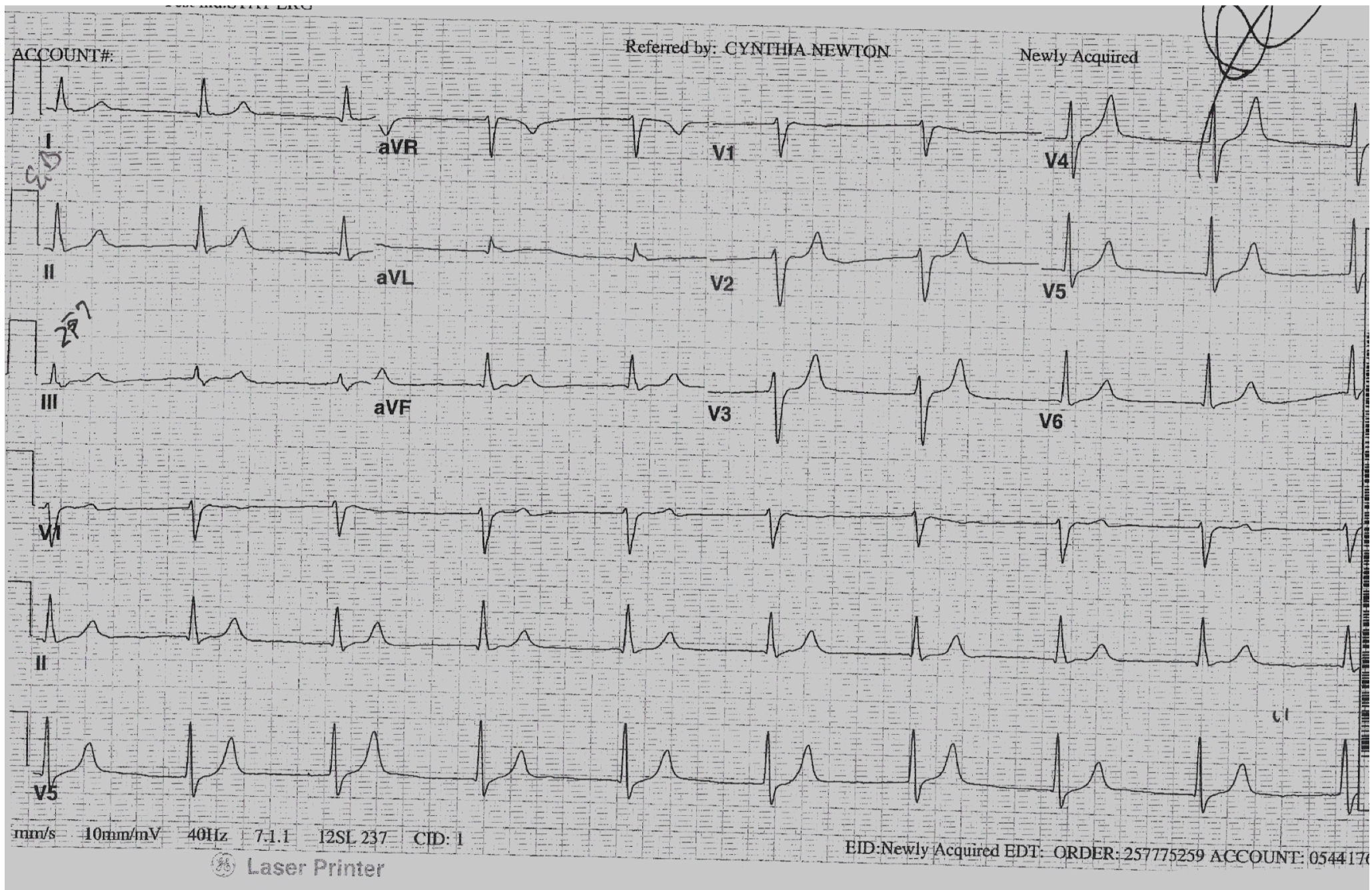

5

Referred by:

Confirmed by: STUART BRESEE, M.D.





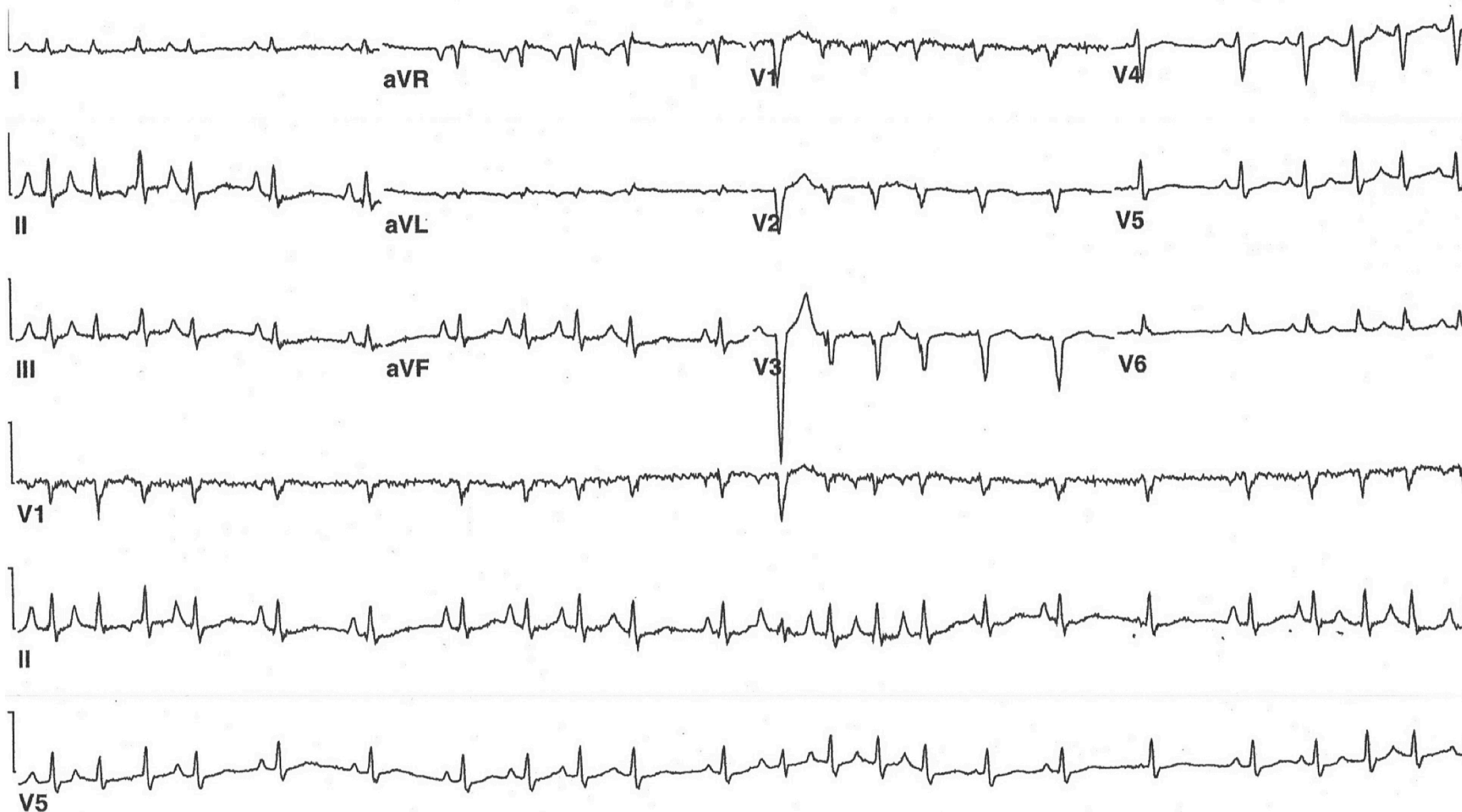

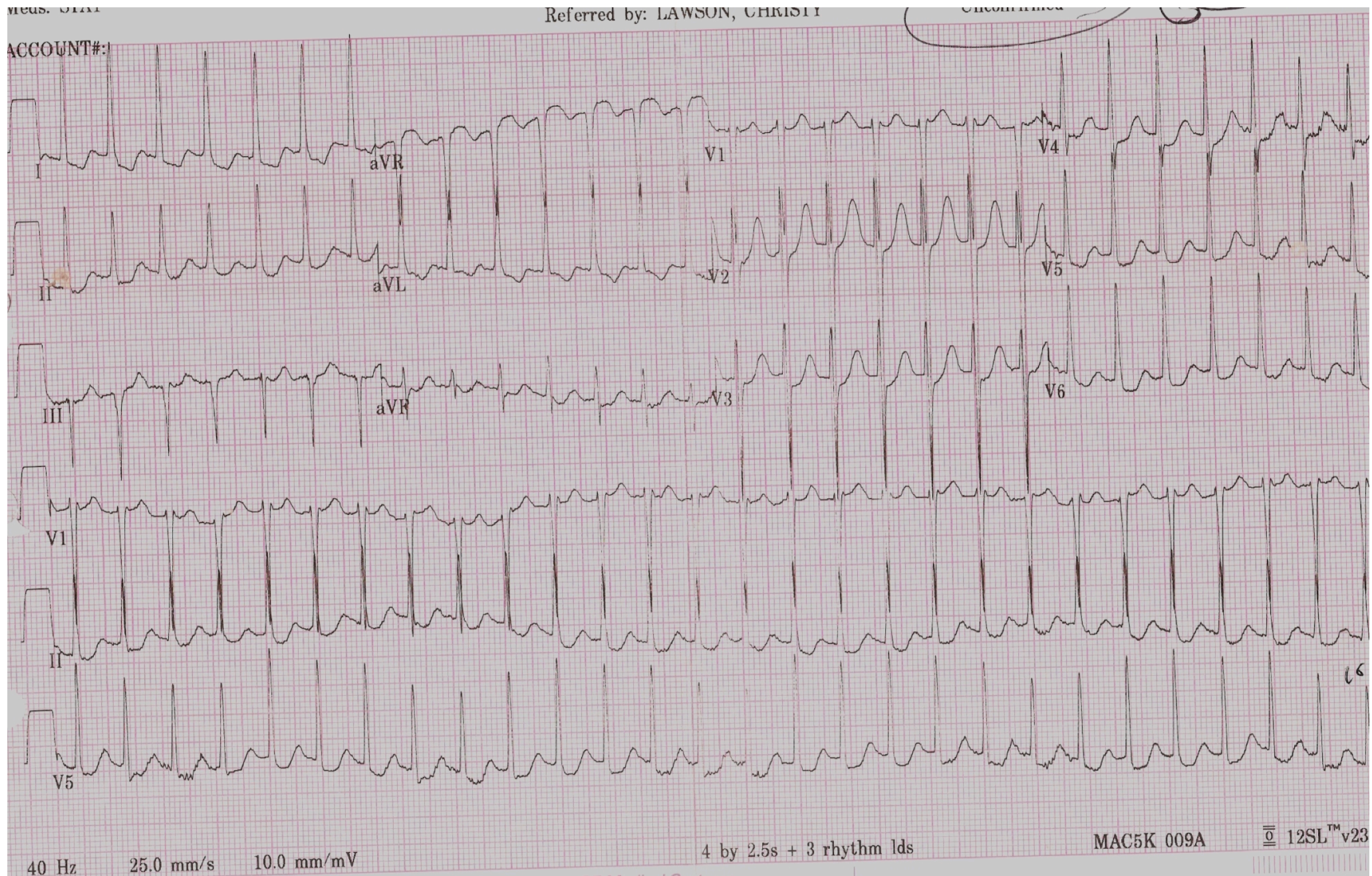

7

Courtesy of Jason E. Roediger, CCT, CRAT



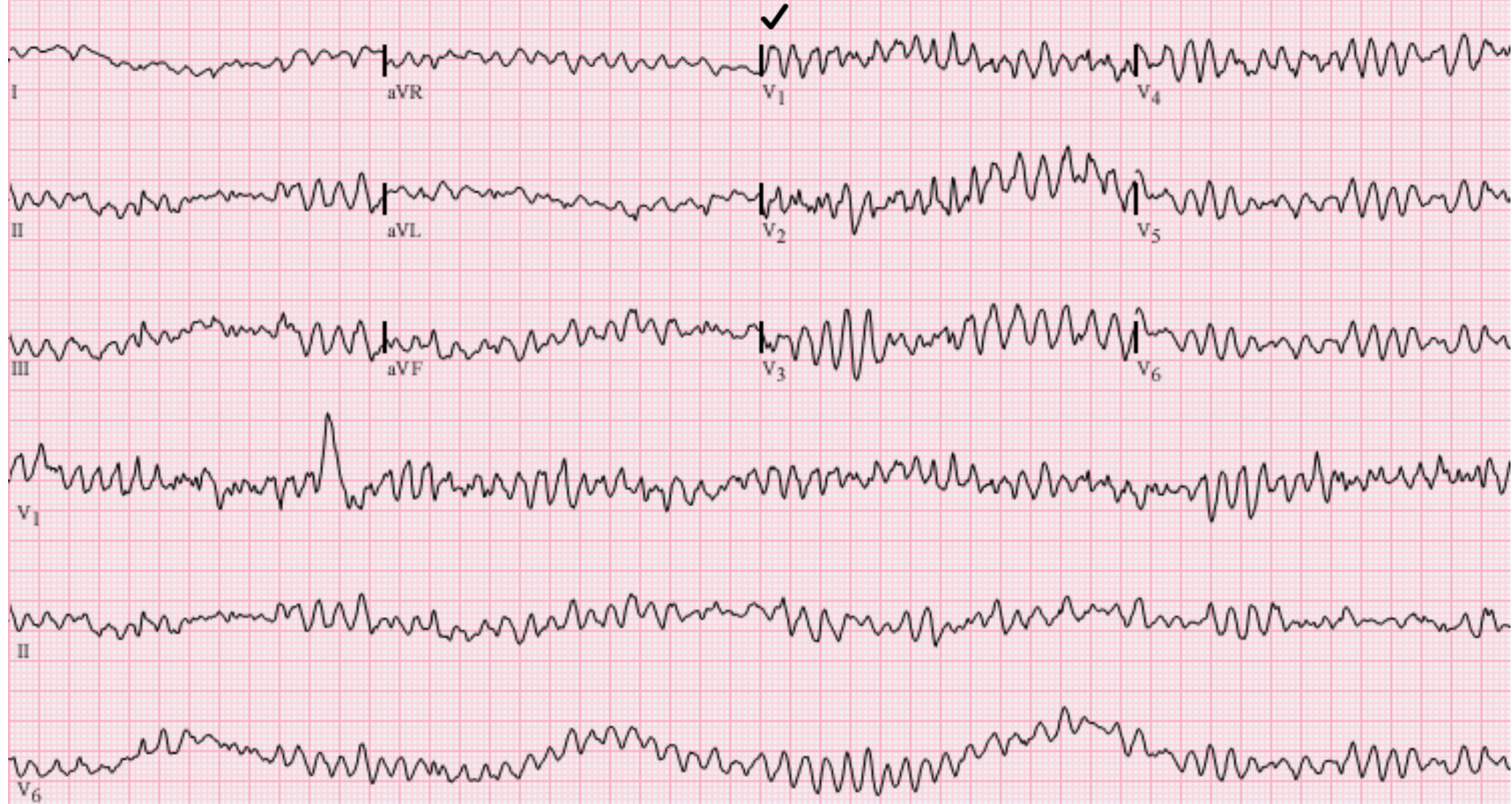

8

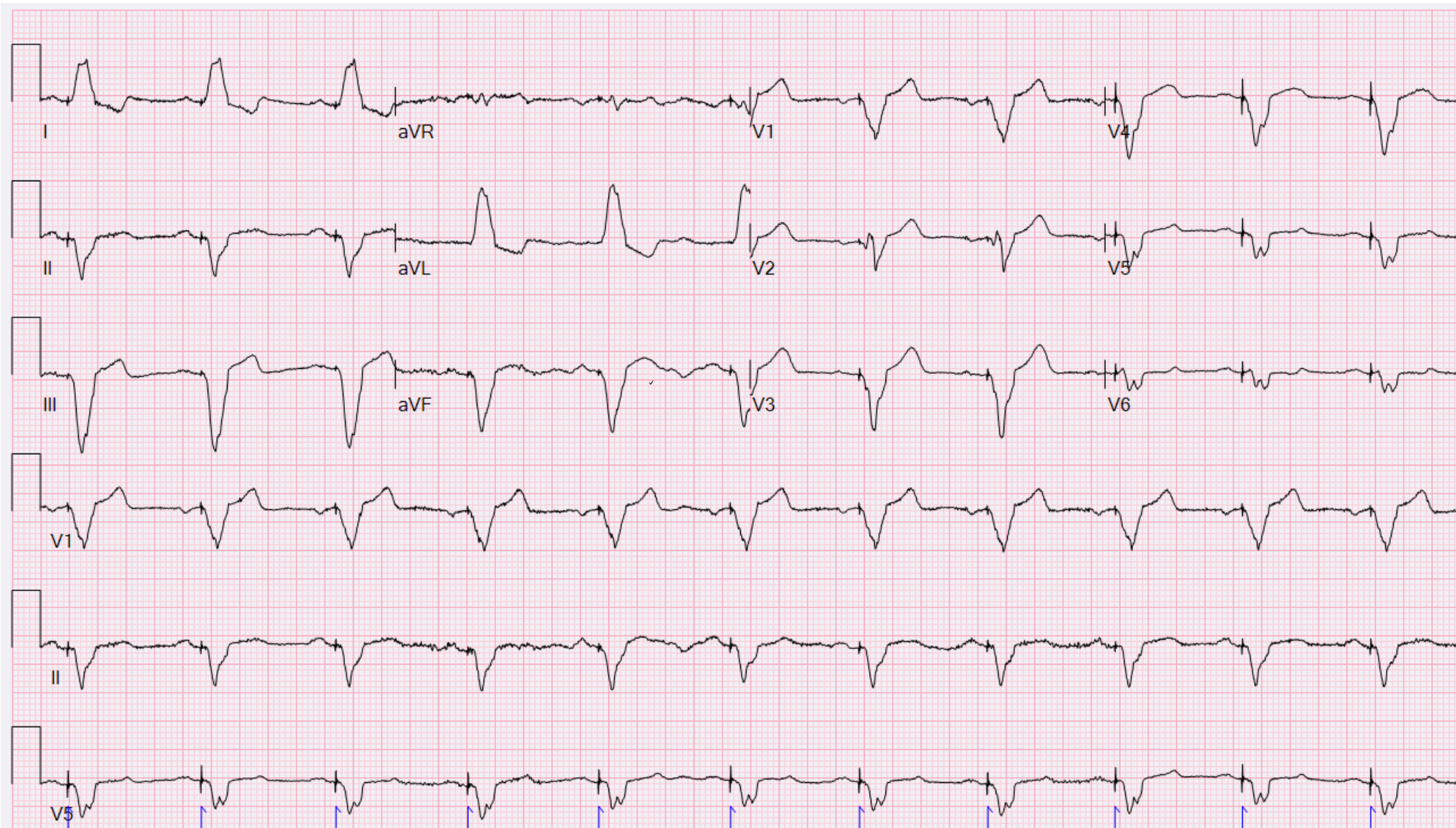

Fig 9.1

A 50 year old man with palpitations



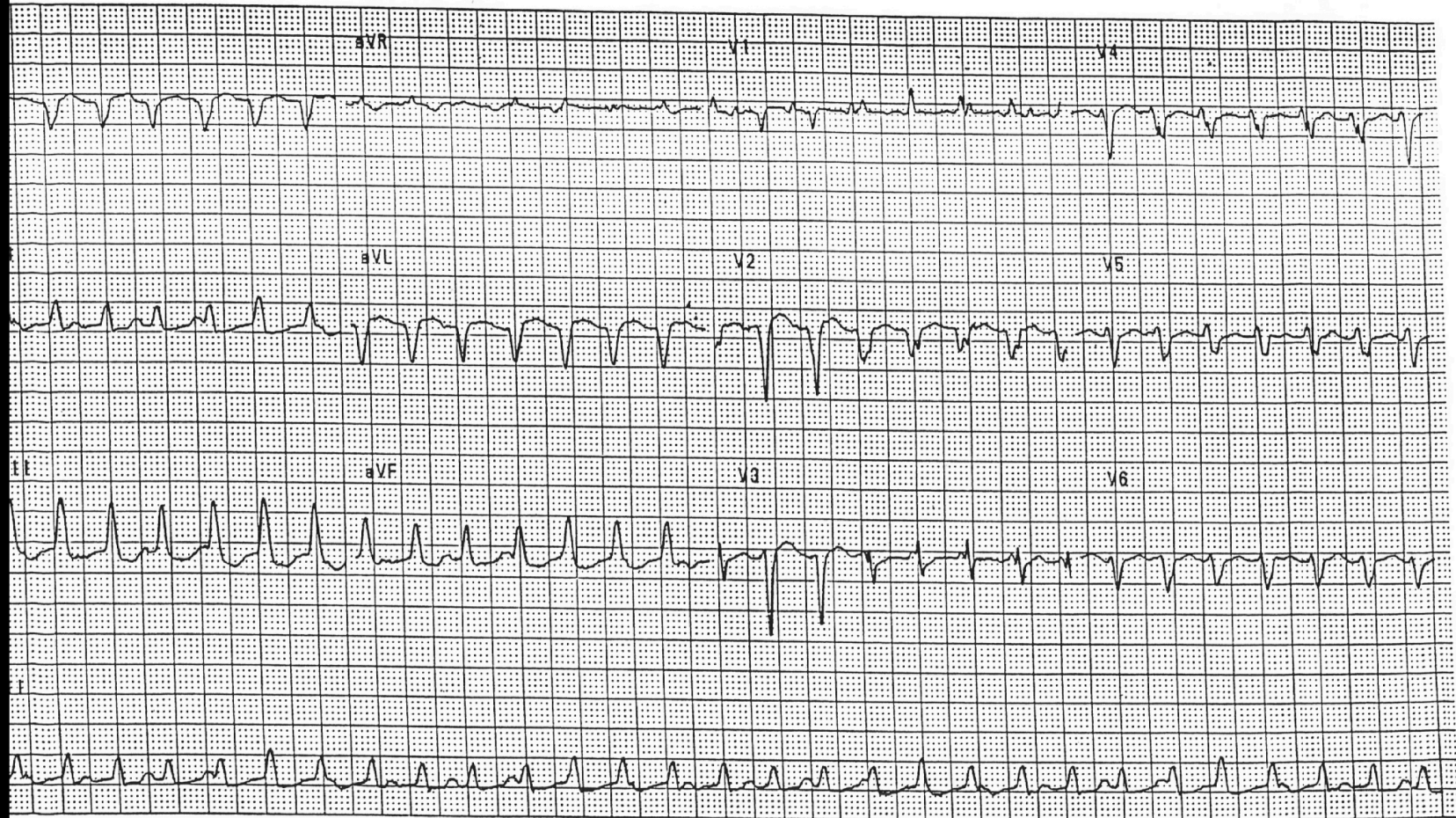

10

