1

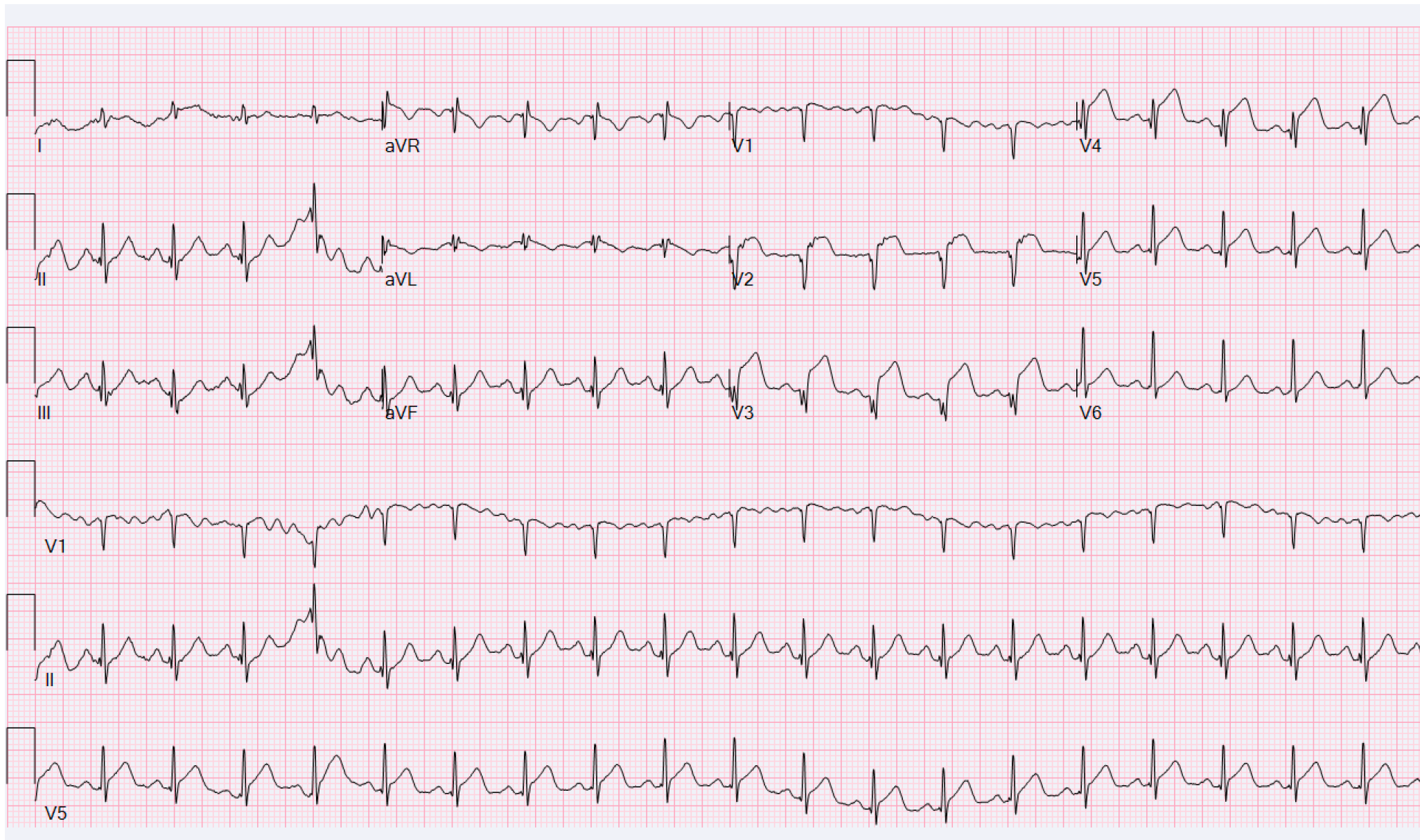

2

P-R-T axes 66 51 103

Referred by: ACKER

Unconfirmed

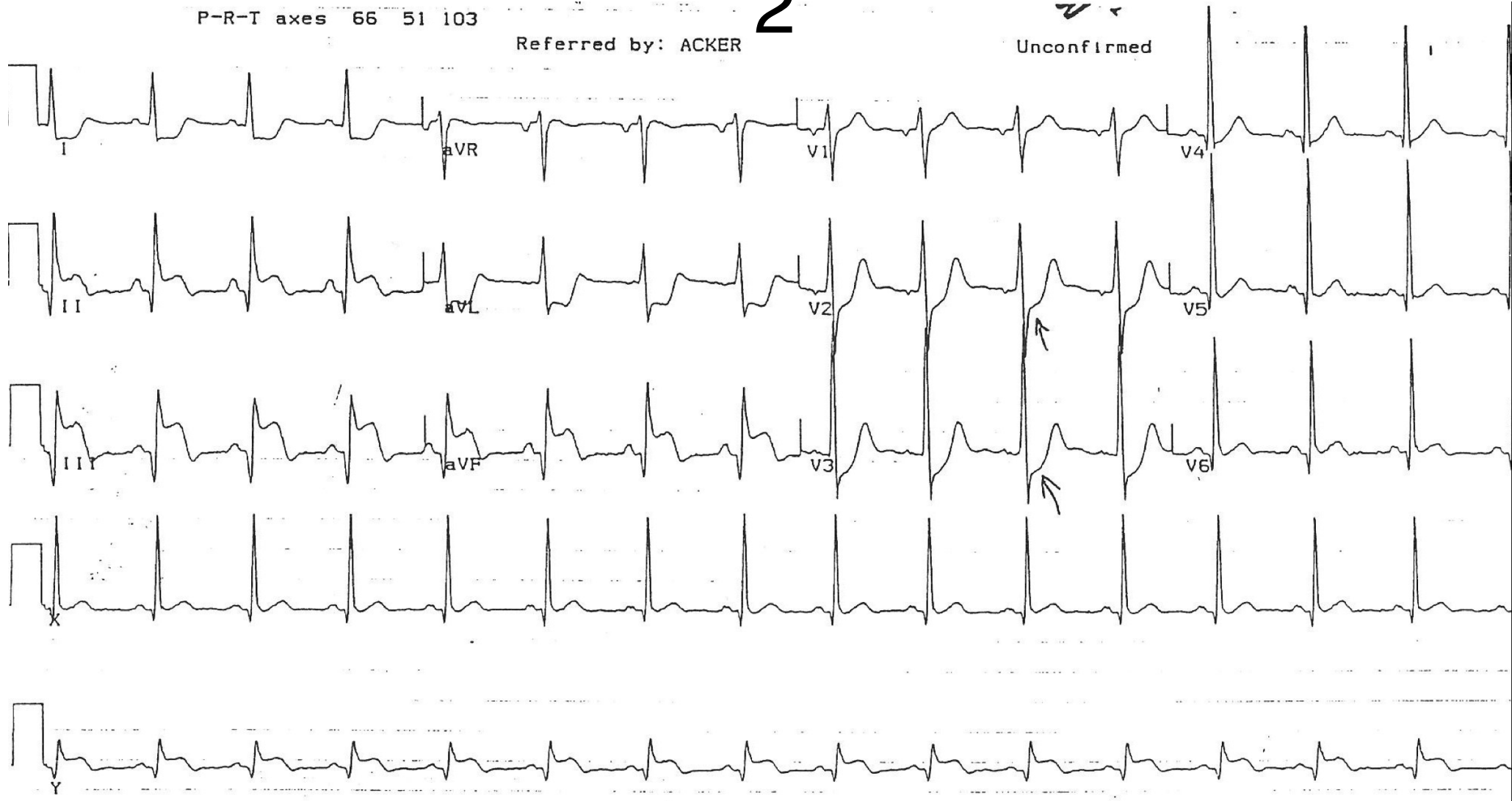

3

AXIS.

referred by: SMITH.

Unconfirmed



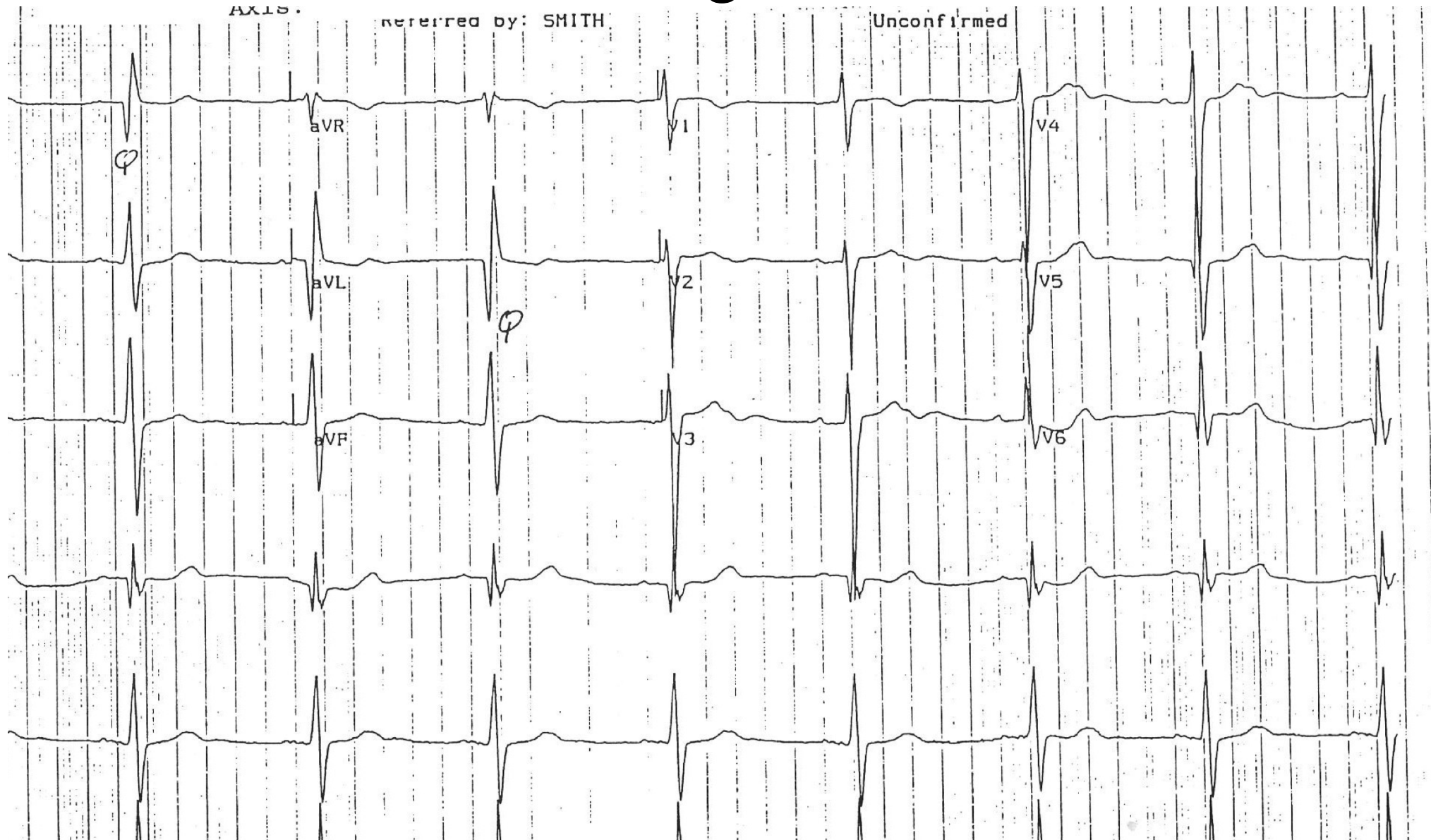

4



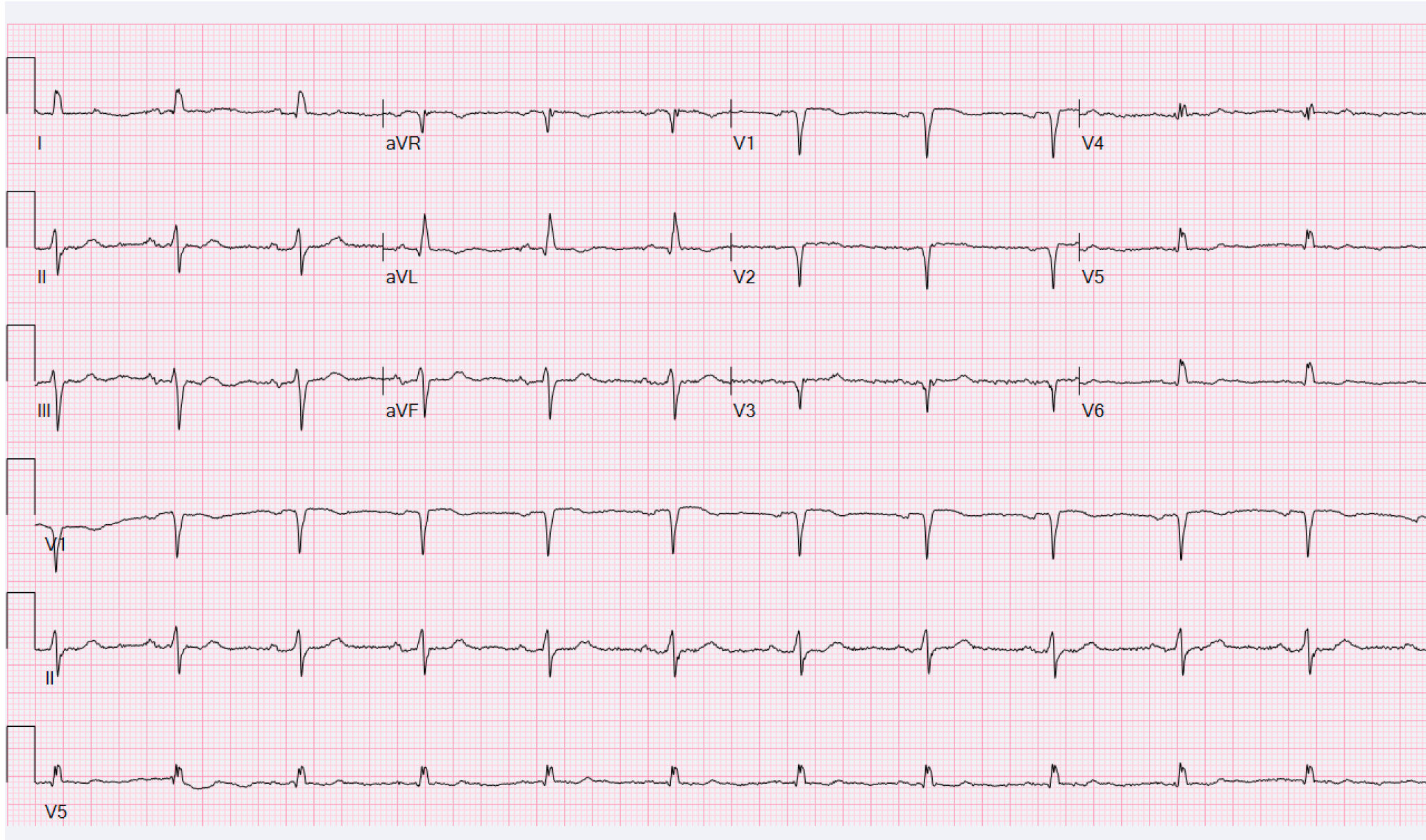

5

Tracing 13

Stem: A 55 year old man is seen in the Emergency Department for intermittent chest discomfort for the past three days.

I-II-III

AVR-AVL-AVF

V1-V2-V3

V4-V5-V6



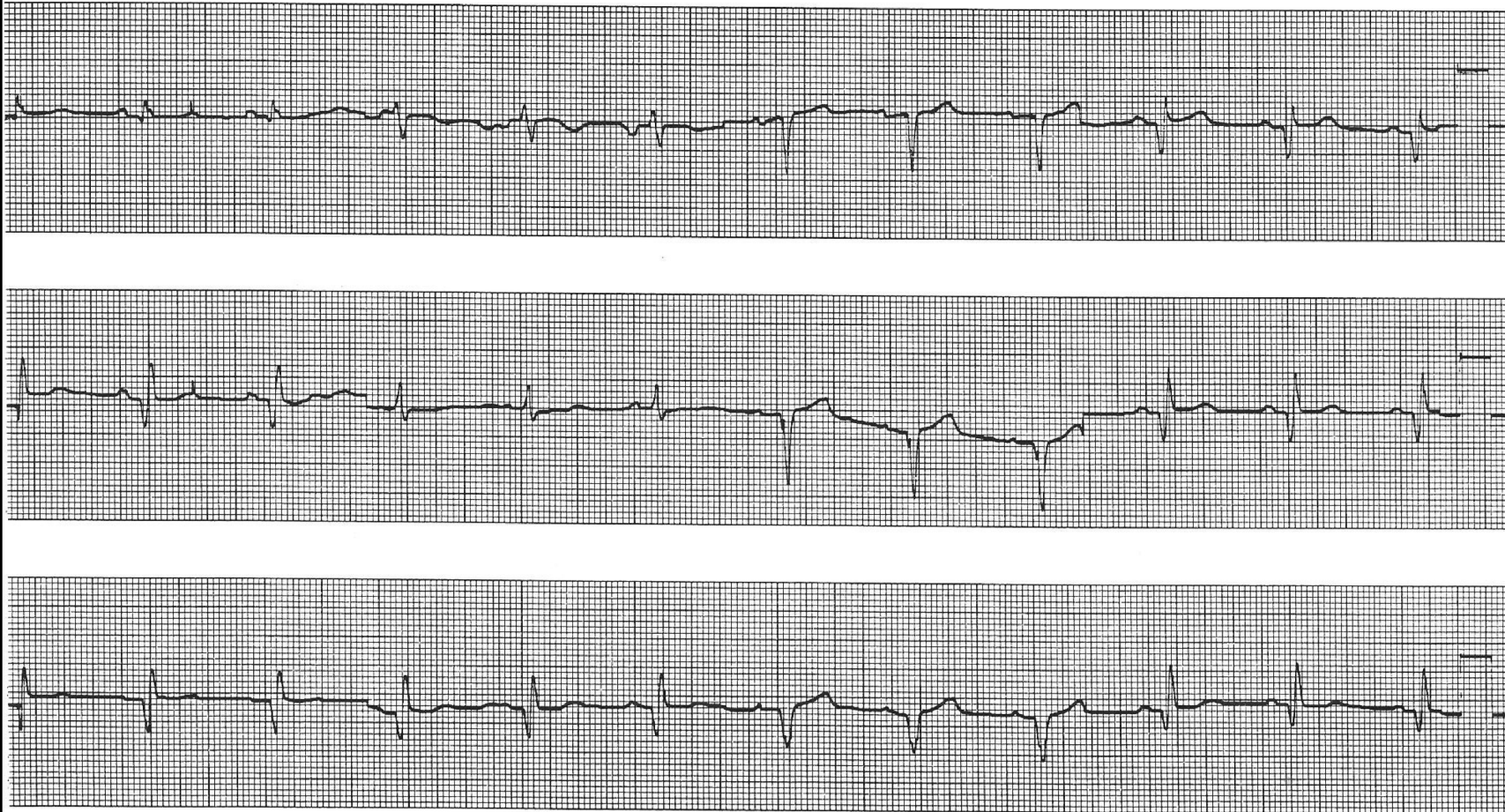

6



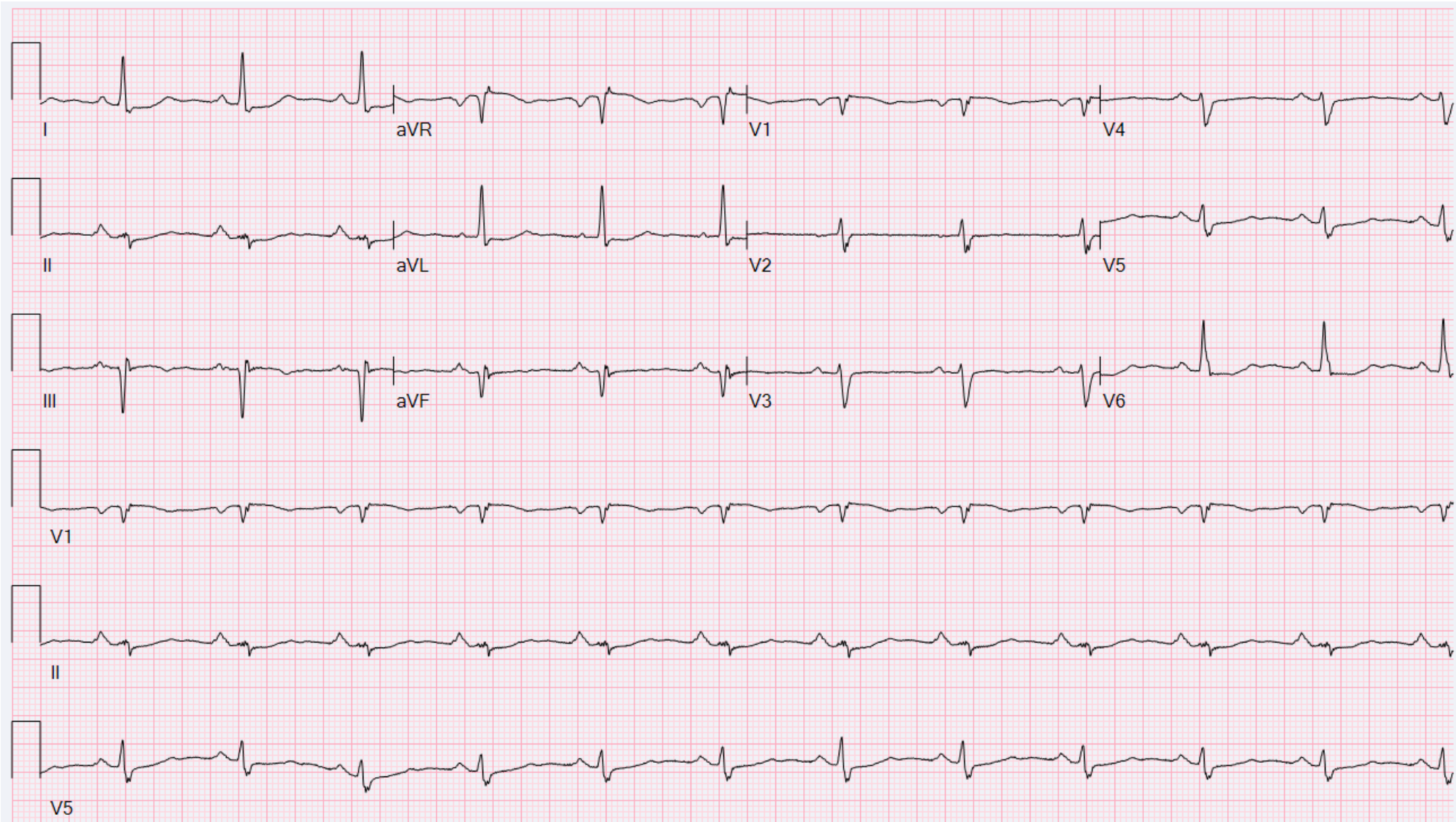

7



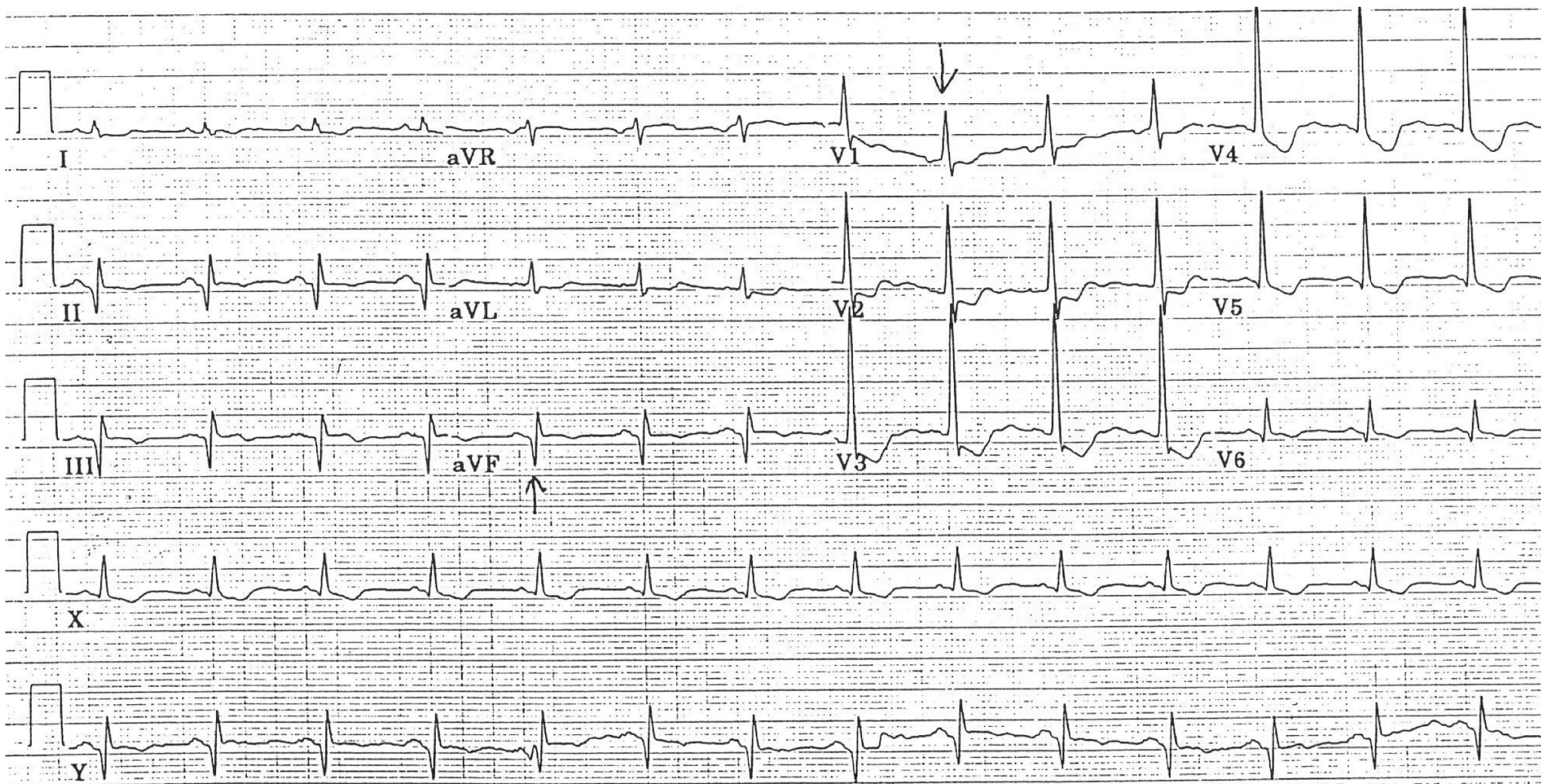

8



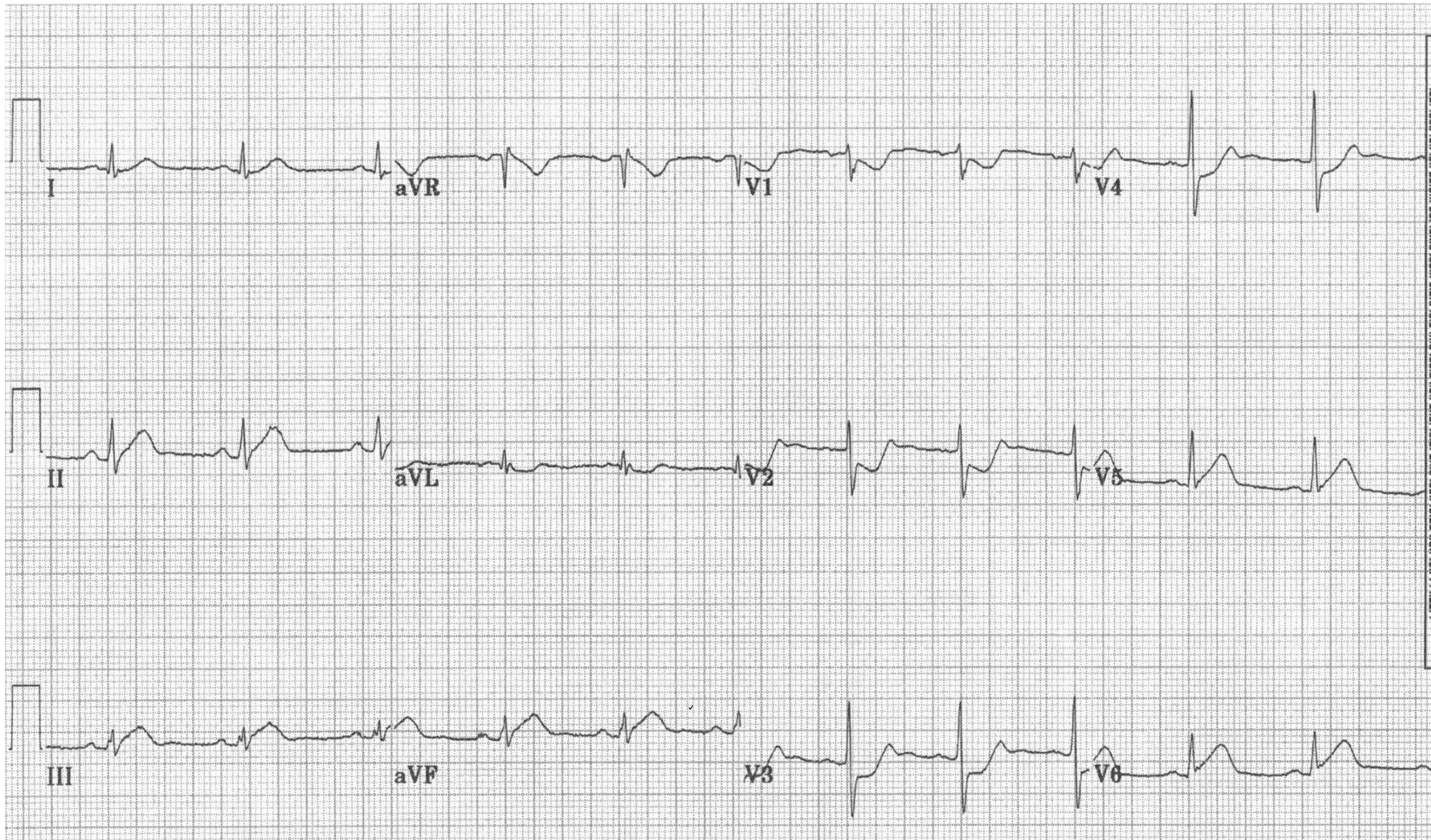

9



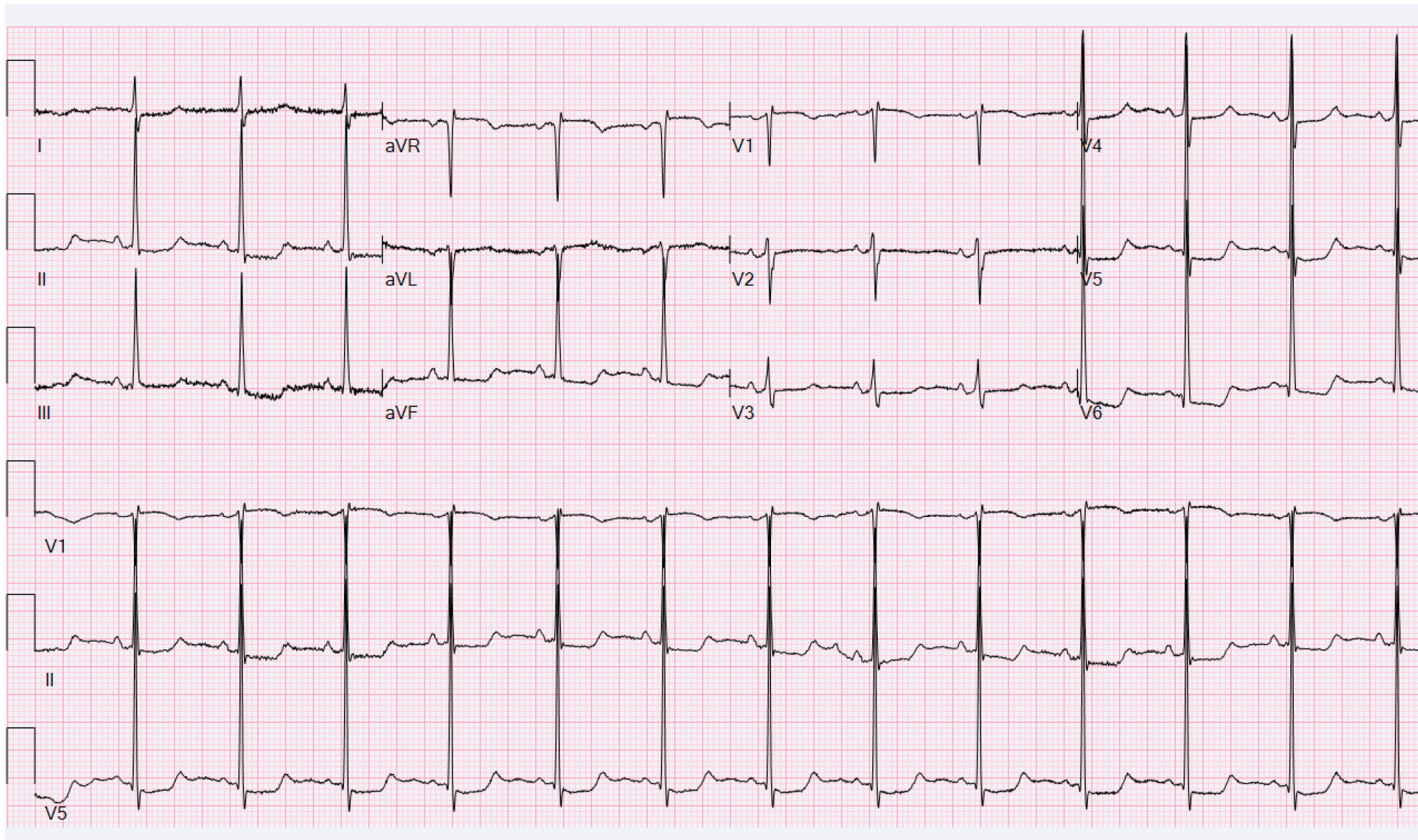

10

