

1. Asymptomatic



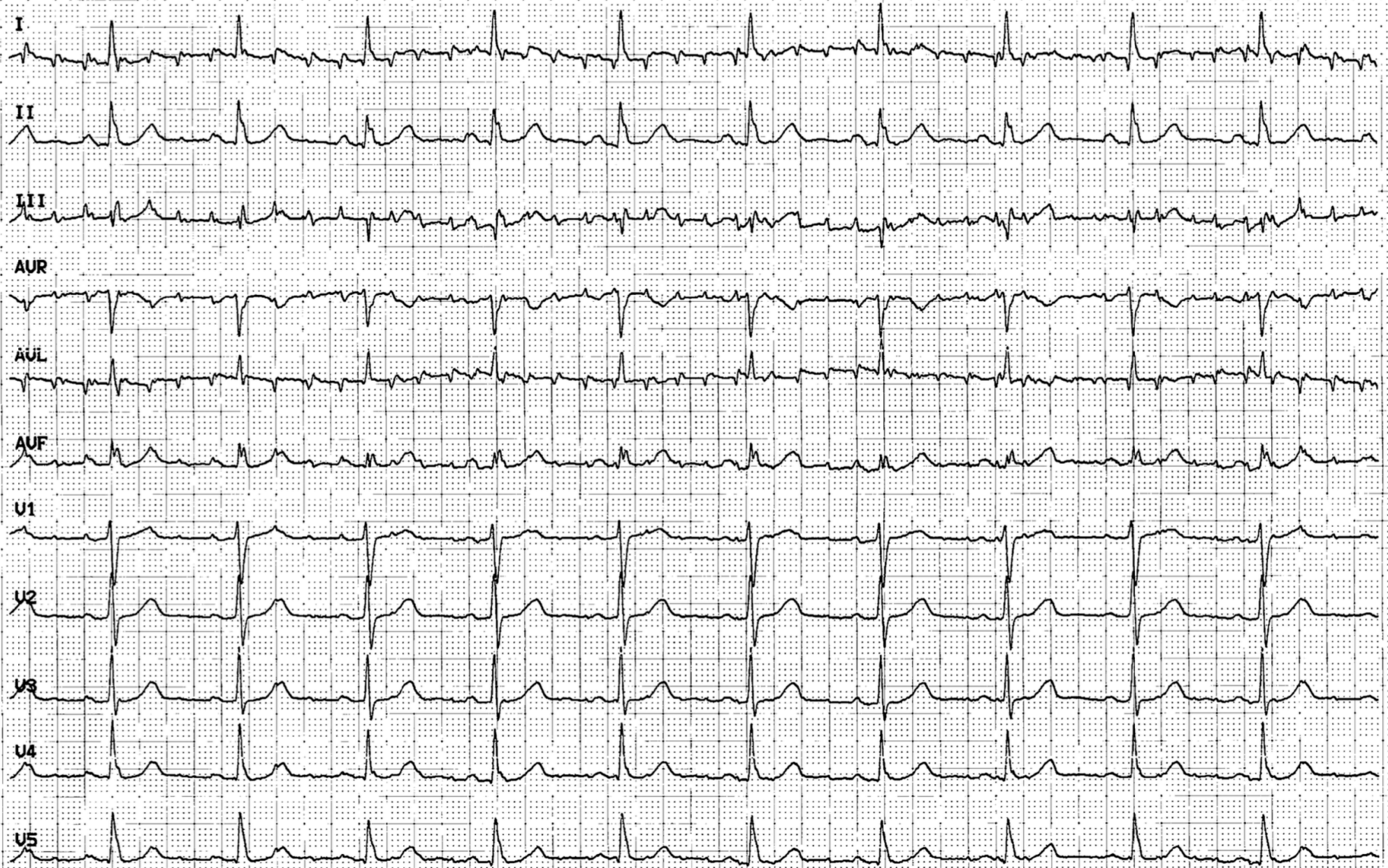

2. Asymptomatic

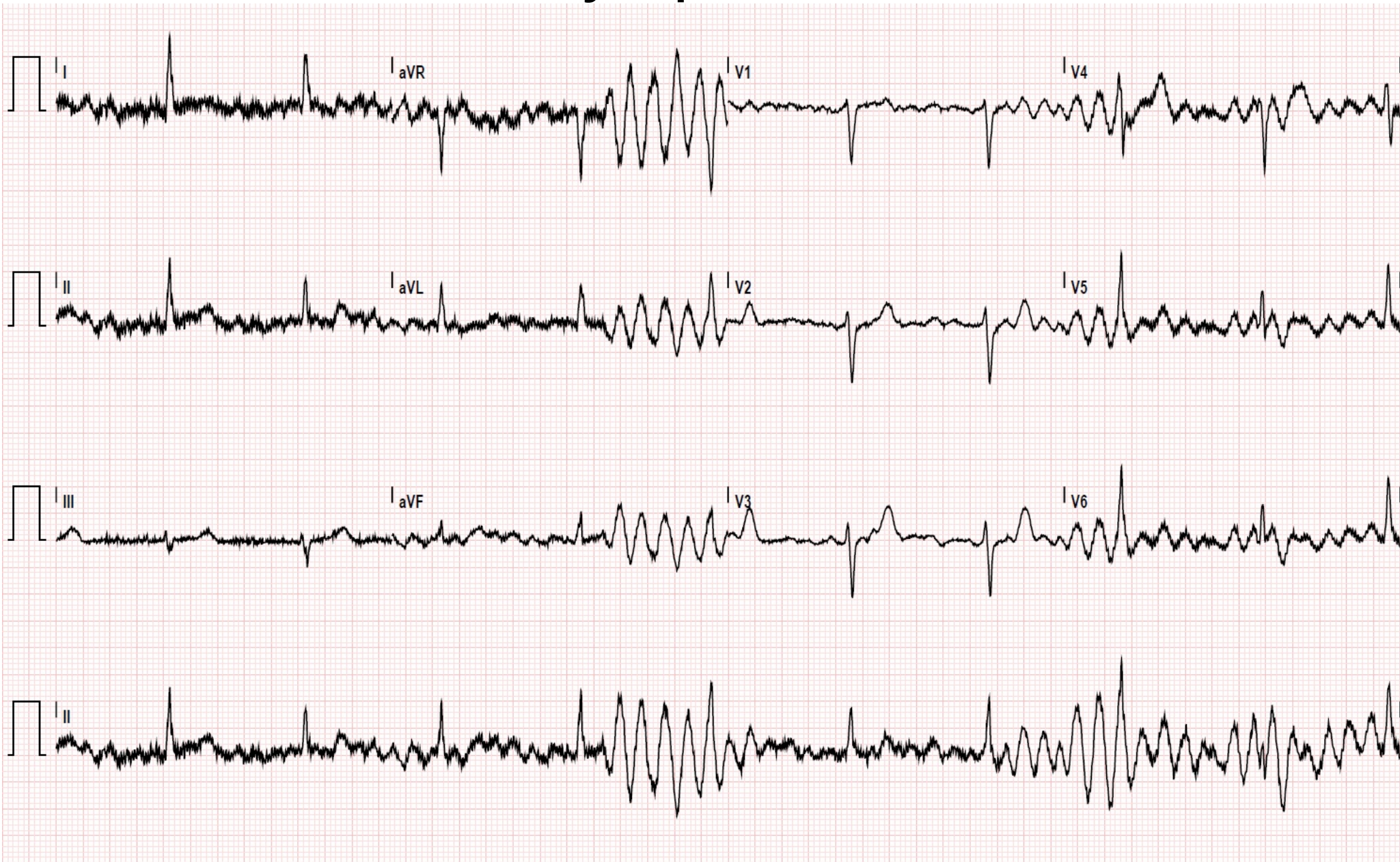

3. Hypotensive



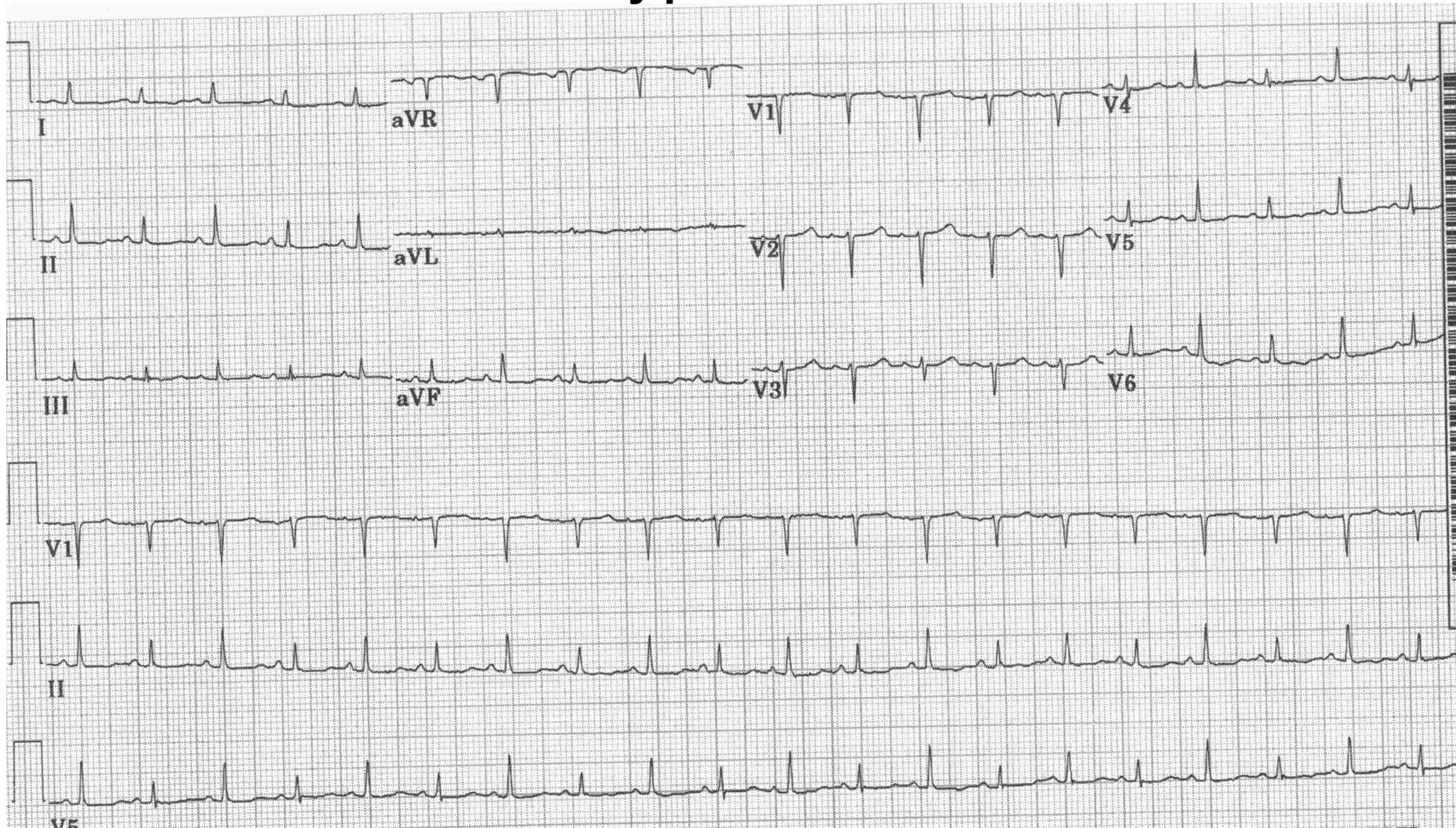

4

Stem: A 69 year old man is seen in the Emergency Department for low back pain.



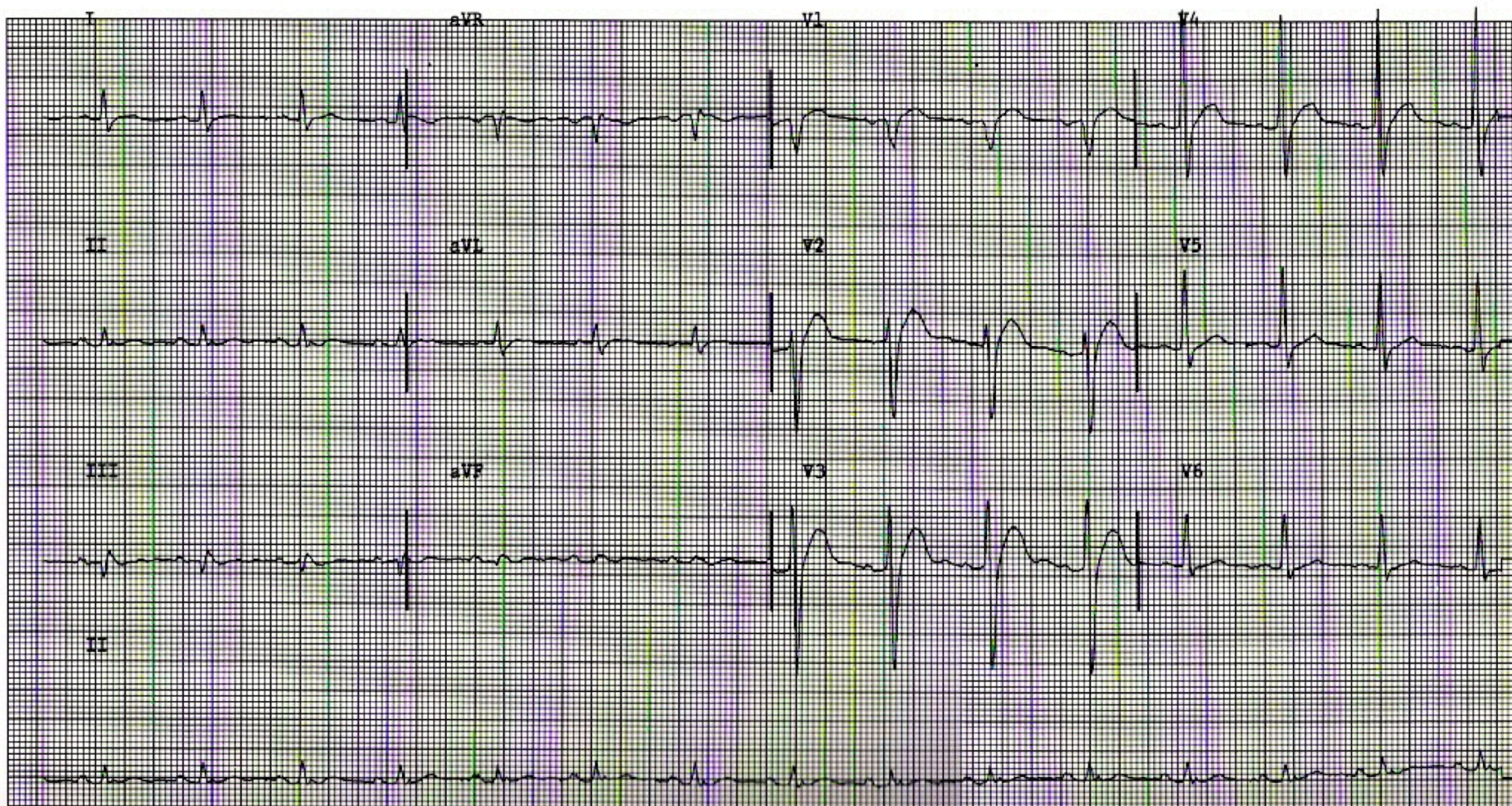

5

Stem: A 23 year old man is on chronic hemodialysis.

I-II-III

AVR-AVL-AVF

V1-V2-V3

V4-V5-V6



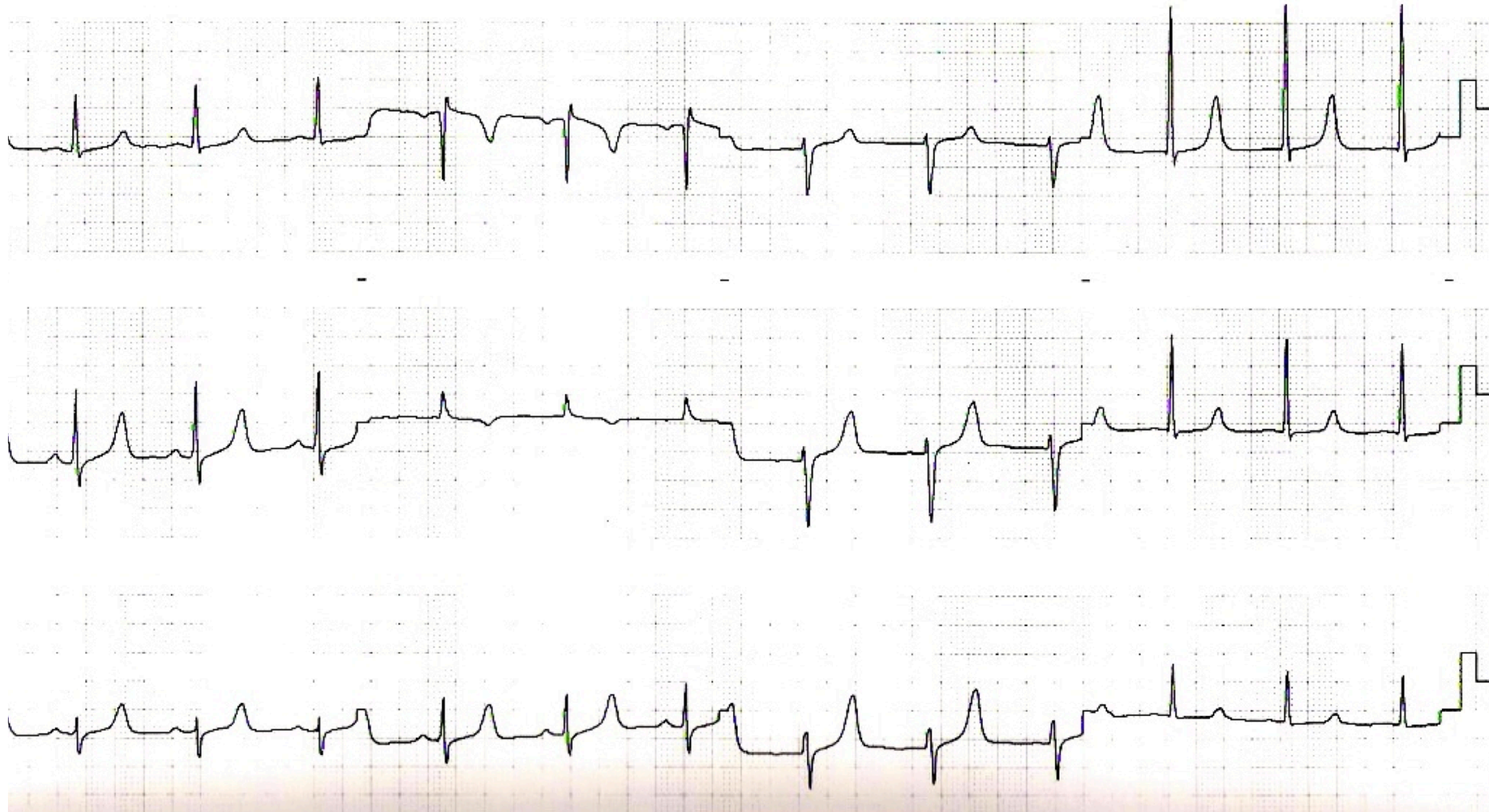

6

Stem: A 56 year old white female, receiving daily diuretic therapy, presents to the ER.

I-II-III

AVR-AVL-AVF

V1-V2-V3

V4-V5-V6



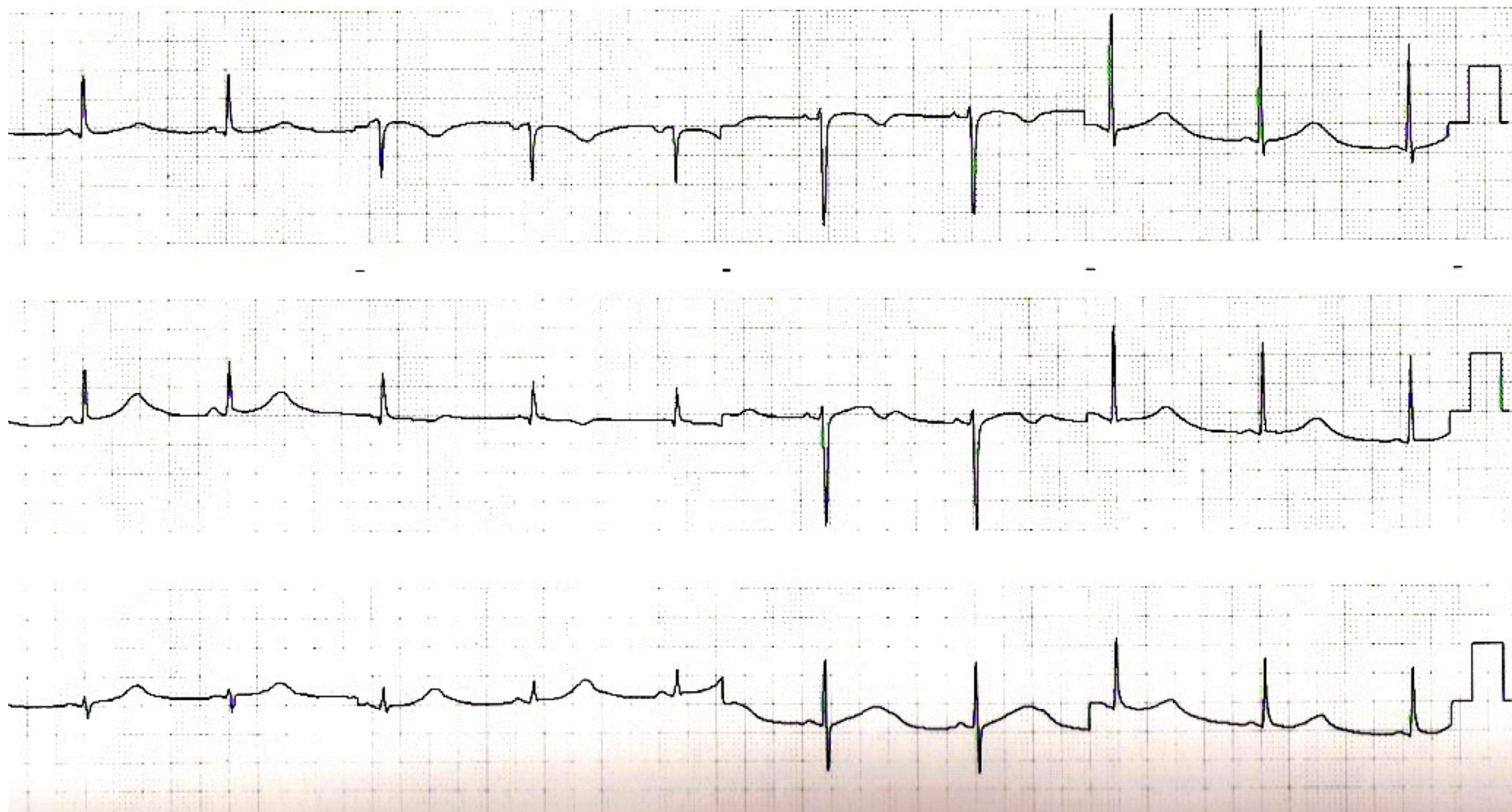

7. Asymptomatic



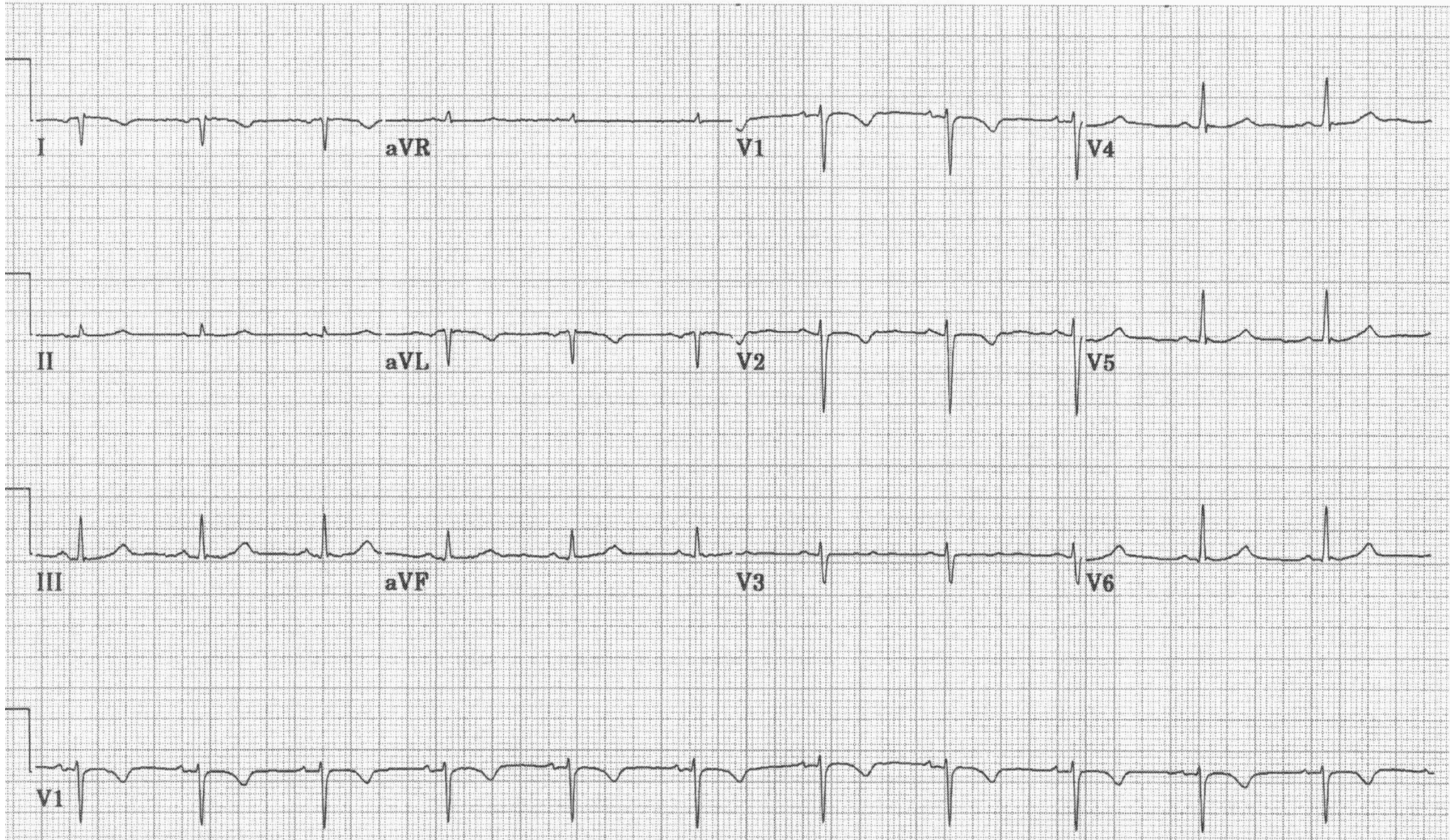

8. 19 yo f with syncope



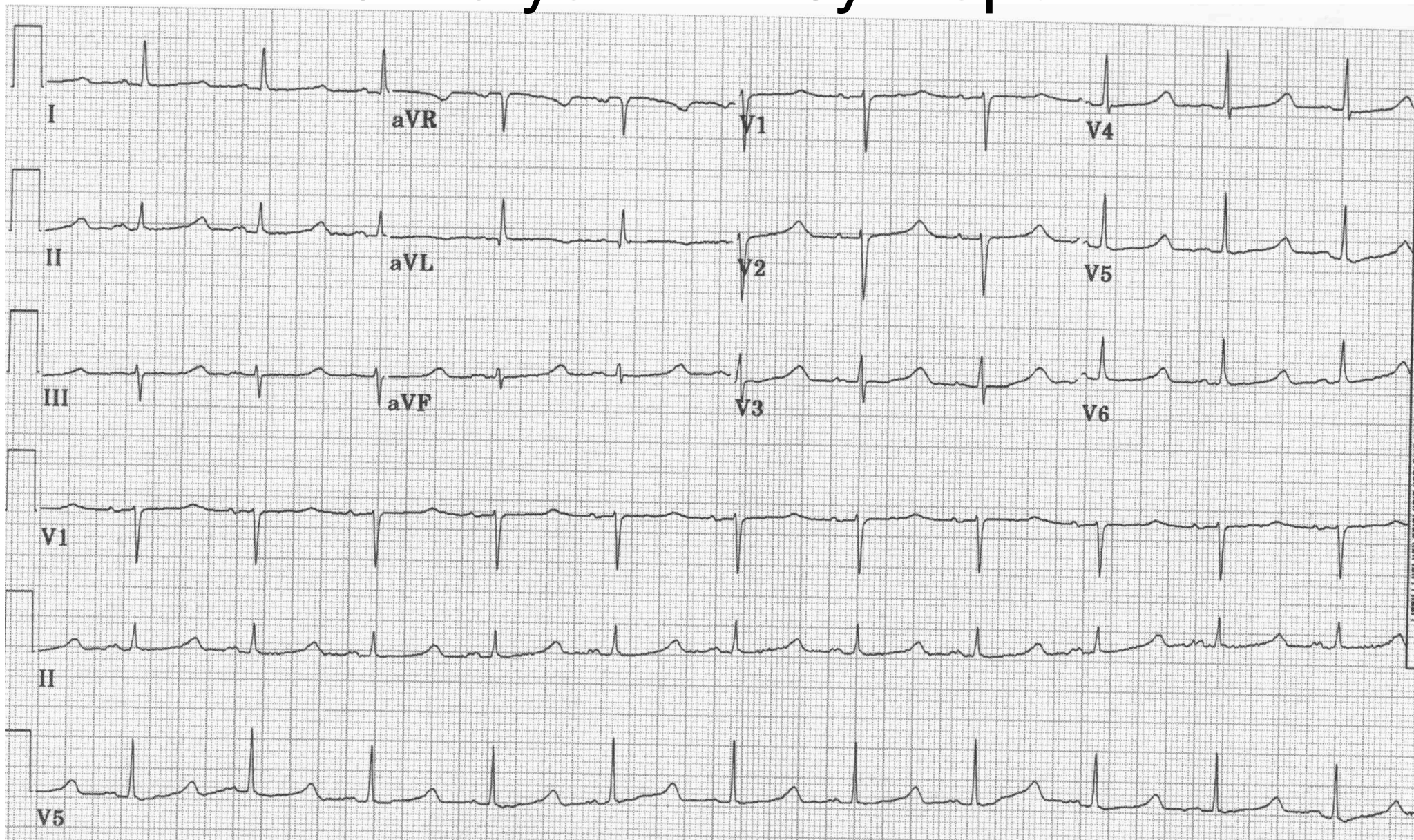

9. Chest Pain

